

#### Contents lists available at ScienceDirect

# Vaccine

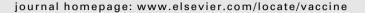



Letter to the Editor

IgA nephropathy in a pediatric patient after receiving the first dose of Pfizer-BioNTech C-OVID-19 vaccine



The Pfizer-BioNTech vaccine (BNT162b2 mRNA) against coronavirus disease 2019 (COVID-19) was granted the US Food and Drug Administration's emergency use authorization in December 2020 for individuals aged ≥ 16 years; this was extended to include children aged 12 to 15 years on May 10, 2021. Few cases of IgA nephropathy (IgAN) flare-up have been reported, showing macroscopic hematuria, following the second dose of COVID-19 vaccine in adult and pediatric patients. [1,2,3,4,5] Herein, we report the first case globally of a pediatric patient with IgAN presenting with macroscopic hematuria < 24 h after the first dose of Pfizer-BioN-Tech vaccine was given to the patient on Friday, 6th August 2021. The patient had no history suggestive of previous COVID-19 infection before vaccination, nor had he suffered any history of reactions to any vaccinations. See Table 1 for clinical information. We conducted further tests: On 31st, August 2021: Yellow colour, hazy appearance, trace protein, RBC: 286/ul (up to 2). On 6th, January 2022: Amber colour, hazy appearance, negative protein, RBC: 160/ul (up to 2). Hence, recent tests showed that microscopic hematuria still persisted but had been reducing.

The patient is a previously healthy 12-year-old boy (Jordanian, BMI: 20.8, non-smoker) who presented with new-onset gross hematuria, proteinuria, and acute kidney injury < 24 h following the first dose of Pfizer-BioNTech vaccine. He had no family history of autoimmune disease, and he was not taking any medications. Urinary tract ultrasound showed normal kidneys with prominent pyramids with type I increased parenchymal echogenicity, no perinephric fluid and no hydronephrosis, no urolithiasis or masses. His gross hematuria self-resolved, but his kidney insufficiency persisted.

Kidney biopsy performed 2 days after admission was consistent with IgAN. Microscopic exam of the biopsy sections revealed 11 glomeruli in the submitted cores, all of which showed mild increase of mesangial cells and matrix; no thickening of capillary loops, segmental sclerosis, crescent formation or necrosis were

seen. Mild interstitial edema was noted. Many of the tubules showed red cell casts with mild tubular injury and flattening of epithelial cells. No interstitial fibrosis or inflammation was seen. No vascular changes were noted. The immunoflourescence studies showed 5 glomeruli revealing granular mesangial deposits of IgA (+1) and C3 (+1), and absence of IgG, IgM, C4 and fibrinogen (Appendix 1). We used the following biomarkers to evaluate kidney sufficiency and follow it up:

- 1. Serum Creatinine (0.53-0.79 mg/dl)
- 2. Serum Urea (15–36 mg/dl)
- 3. Urinalysis

The patient received intravenous methylprednisolone pulse therapy, and his follow-up serum creatinine level showed improvement. The patient was discharged with enalapril 5 mg tablet, prednisolone 5 mg tablet and esomeprazole 20 mg tablet once daily.

It is not yet clear how COVID-19 vaccination may be associated with IgAN flares. We concur with previous authors' statements that symptoms of IgAN should be monitored closely following COVID-19 vaccination, as it may uncover previously undiagnosed glomerulonephritis in pediatric patients [1,2,3,4,5].

#### **Author contributions**

All authors contributed in drafting, reviewing, and revising this letter.

## **Declaration of Competing Interest**

The authors declare that they have no known competing financial interests or personal relationships that could have appeared to influence the work reported in this paper.

**Table 1**Clinical characteristics of a pediatric patient with IgAN flare following COVID-19 vaccination.

Variables (reference range)	After COVID-19 vaccination	Variables (reference range)	After COVID-19 vaccination
Clinical symptoms/signs on	Fever	Sodium (serum)	Day 2: 140
admission	Fatigue	(133-150 mmol/l)	Day 3: 140
	Swelling and pain at injection site	` ' '	Day 5: 137
	New-onset macroscopic		Day 7: 138
	hematuria (dark red) 4 times		- <b>y</b>
	daily		
	Stage I hypertension		4 days post discharge: 137
Antineutrophil cytoplasmic	Day 2: cANCA: 2.5	Potassium (serum)	Day 2: 3.78
antibodies (ANCA-ELISA) Positive: >5.0	Day 2: pANCA: 1.5	(3.5–5.3 mmol/l)	Day 3: 4.05
Total Protein (serum) (6-8 g/dl)	Day 2: 7.2		Day 4: 4.87
Albumin (serum) (3.8–5.4 g/dl)	Day 2: 4.1		Day 5: 4.64
Complement 3 (serum) (90–180 mg/	Day 2: 137		Day 7: 4.26
dl)	3		.,
Complement 4 (serum) (10–40 mg/ dl)	Day 2: 21		4 days post discharge: 4.89
Anti-streptolysin O Titer (<200 IU/ml)	Day 2: 47	Chloride (serum)	Day 2: 103.6
Antinuclear antibodies (ANA abnormal > 1.2)	Day 2: 0.4	(98–111 mmol/l)	Day 3: 105.8
C-Reactive Protein (0.1-2.8 mg/dl)	Day 2: 51.23		Day 5: 105.7
Urea (serum) (15–36 mg/dl)	Day 2: 61		Day 7: 101.5
	Day 3: 62		4 days post discharge: 100.2
	Day 4: 88		
	Day 5: 91	Calcium (serum)	Day 2: 9.5
	Day 7: 68	(8.8-10.8 mg/dl)	Day 3: 9.73
	4 days post discharge: 65	( )	Day 4: 10.3
Creatinine (serum) (0.53–0.79 mg/dl)	Day 2: 1.77		Day 5: 9.67
	Day 3: 1.74		Day 7: 9.96
	Day 4: 1.59		4 days post discharge: 9.66
	Day 5: 1.39	Phosphorus (serum)	Day 2: 5.03
	Day 7: 1.39	(4-7 mg/dl)	Day 3: 5.87
	4 days post discharge: 0.87	017	Day 4: 5.87
Uric acid (serum) (3.5–7.2 mg/dl)	Day 2: 6.3		Day 5: 5.02
	Day 3: 6.0		Day 7: 5.72
	Day 4: 6.2		4 days post discharge: 3.22
	Day 5: 5.1	Urine analysis	Day 2: Dark red, Turbid appearance, Heavy proteinuria (1.7 g/l),
	24, 51 511	crine unaryons	WBC: 16/ul (up to 5), RBC: 1920/ul (up to 2)
	Day 7: 5.1		Day 7: Yellow colour, Hazy appearance, Trace protein, WBC: 22/ul (up to 5), RBC: 254/ul (up to 2)
	4 days post discharge: 3.6		Four days post discharge: Yellow colour, Hazy appearance, Trace protein, WBC: 10/ul (up to 5), RBC: 992/ul (up to 2)
Bicarbonate (serum) (20–28 mmol/l)	Day 2: 20.5		
	Day 3: 19.1		
	Day 4: 16.5		
	Day 5: 18.4		
	Day 7: 22.2		
	4 days post discharge: 137		
	J- 1		

# Appendix A. Supplementary material

Supplementary data to this article can be found online at https://doi.org/10.1016/j.vaccine.2022.03.003.

### References

- [1] Rahim SEG, Lin JT, Wang JC. A case of gross hematuria and IgA nephropathy flare-up following SARS-CoV-2 vaccination. Kidney Int 2021;100:238.
- [2] Negrea L, Rovin BH. Gross hematuria following vaccination for severe acute respiratory syndrome coronavirus 2 in 2 patients with IgA nephropathy. Kidney Int 2021;99(6):1487. <a href="https://doi.org/10.1016/j.kint.2021.03.002">https://doi.org/10.1016/j.kint.2021.03.002</a>.
- [3] Perrin P, Bassand X, Benotmane I, Bouvier N. Gross hematuria following SARS-CoV-2 vaccination in patients with IgA nephropathy [e-pub ahead of print]. Kidney Int. 10.1016/j.kint.2021.05.022.
- [4] Tan HZ, Tan RY, Choo JCJ, et al. Is COVID-19 vaccination unmasking glomerulonephritis [e-pub ahead of print]. Kidney Int. 10.1016/j. kint.2021.05.009.

[5] Hanna C, Herrera Hernandez LP, Bu L, Kizilbash S, Najera L, Rheault MN, et al. IgA nephropathy presenting as macroscopic hematuria in 2 pediatric patients after receiving the Pfizer COVID-19 vaccine. Kidney Int 2021;100(3):705–6. https://doi.org/10.1016/j.kint.2021.06.032.

> Derar H. Abdel-Qader <sup>a</sup> Issa Hazza Alkhatatbeh <sup>b</sup>

> > Wail Hayajneh <sup>c</sup> Hassan Annab <sup>b</sup>

Ahmad Z. Al Meslamani d,\*

Reem A. Elmusa e

<sup>a</sup> Faculty of Pharmacy & Medical Sciences, University of Petra, Amman, Jordan

<sup>b</sup> Nephrology Department, Jordan Hospital, Amman, Jordan <sup>c</sup> Department of Pediatrics, Saint Louis University, USA

<sup>d</sup> AAU Health and Biomedical Research Center, Al Ain University, Abu Dhabi, United Arab Emirates <sup>e</sup> Department of Pediatrics, Jordan University Hospital, Jordan \* Corresponding author.

E-mail addresses: ahmad.almeslamani@aau.ac.ae, Amaslamanie1095@gmail.com (A.Z. Al Meslamani) Received 30 August 2021 Received in revised form 17 February 2022 Accepted 1 March 2022

Available online 24 March 2022